

Lieferschein

Deutsche Zentralbibliothek für Medizin Köln

- Dokumentlieferung –
Gleueler Str. 60

D-50931 Köln

Tel.: ++49-221-478-7109
Fax: ++49-221-478-7451
Email: dokulieferung@zbmed.de

Empfänger

Klinikum Chemnitz gGmbH

D-09116 Chemnitz

Flemmingstraße 2

Angaben zur Bestellung:

Bestelldatum: 2010-04-22 07:47:26
Bestellnummer: SUBITO:VE10042200191 E034341485
Name des Bestellers: Klinikum Chemnitz gGmbH
Benutzerkennung: SLS03X01072
Lieferdatum: 2010-04-26 00:00:00
Lieferpriorität: NORMAL
Aktueller Lieferweg: Email
E-Mail Adresse: z.bibliothek@skc.de

Bemerkungen zur Auslieferung:

Angaben zum Dokument:

Signatur: Zs.A 5795
Autor:
Titel: The cerebellum
Jahr: 2/1
Band / Jahrgang: 2003
Seiten: 62-70
Aufsatzautor: Pletnikov MV
Aufsatztitel:
ISSN:
ISBN: 1473-4222
CODEN:

Ihre Bemerkung zur Bestellung: Scholbach 77/1

subito Urheberrechtshinweis



Die Bestellung und Nutzung der über subito gelieferten Aufsatzkopien unterliegen den urheberrechtlichen Bestimmungen. Mit der Registrierung bei subito, verpflichten Sie sich diese einzuhalten, d.h. insbesondere, dass die Kopien ausschließlich zum eigenen Gebrauch bestimmt sind und nicht an Dritte weitergegeben werden dürfen.

Sofern Sie eine Lieferung per Email oder FTP erhalten, dürfen Sie die Kopie nur einmal ausdrucken und müssen diese anschließend dauerhaft löschen.

Die Kopien sind mit einem Wasserzeichen versehen, welches ein Urheberrechtsvermerk enthält. Das von subito e.V. angebrachte Wasserzeichen darf nicht entfernt werden.

Exploring the cerebellum with a new tool: neonatal Borna disease virus (BDV) infection of the rat's brain

Mikhail V Pletnikov¹, Steven A Rubin⁴, Timothy H Moran¹ and Kathryn M Carbone^{1,2,3}

¹Department of Psychiatry and Behavioral Sciences, Johns Hopkins University School of Medicine, Baltimore, Maryland, USA

²Department of Medicine, Johns Hopkins University School of Medicine, Baltimore, Maryland, USA

³OD/CBER/FDA, Bethesda, Maryland, USA

⁴LPRVD/DVP/OVRR/CBER/FDA, Bethesda, Maryland, USA

Cerebellar pathology has been associated with a number of developmental behavioral disorders, including autism spectrum disorders. Despite the fact that perinatal virus infections have been implicated in neurodevelopmental damage, few animal models have been developed to study the pathogenesis involved. One of the most interesting *in vivo* models of virus-induced cerebellar damage is the neonatal Borna disease virus (BDV) infection of the rat brain. The present review describes molecular, cellular, neuroanatomical, neurochemical and behavioral features of the BDV model and also provides a basis for a new understanding of the pathogenic mechanisms of cerebellar malformation and associated behavioral deficits.

Keywords:

Borna – cerebellum – developmental disorders – animal models

Pletnikov MV, Rubin SA, Moran TH, Carbone KM.

Exploring the cerebellum with a new tool: neonatal Borna disease virus (BDV) infection of the rat's brain.

Cerebellum 2003; 2: 62–70

Introduction

The cerebellum has long been considered the motor/balance/posture coordinator. This view of the cerebellum has expanded over the past decade and we now know that it is a far more complex structure also involved in the regulation of emotions, language and cognition.^{1,2} Cerebellar pathology has been described in patients with schizophrenia,^{3,4} autism,^{5,6} and attention deficit/hyperactivity disorder,⁷ suggesting that some mood and cognition deficits could be due to cerebellar abnormalities.^{2,8} However, it has been extremely difficult to attribute particular pathology of the cerebellum to distinct symptoms and syndromes of autism or schizophrenia since these disorders of neurodevelopment, make it impossible to sort out primary and secondary alterations in the abnormally developing human brain.⁸

Animal models are valuable to better understand the pathogenesis of abnormal maturation of the cerebellum and effects of cerebellar injury on the other areas of the brain, including structural and functional changes in brain regions intimately connected with the cerebellum.^{9,10} Numerous animal models of early cerebellar damage have been developed using genetic, lesion and neurotoxic manipulations.^{11–14} However, relatively few

animal models of cerebellar damage have undergone substantial characterization despite the fact that perinatal virus infections have been associated with abnormal brain maturation and resultant neurological and behavioral deficits.^{15–17}

Virus infections and the cerebellum

The cerebellum continues to develop postnatally in humans and animals.⁹ During the early postnatal period, the normal cerebellum undergoes a dramatic increase in size and acquires its foliage and laminar organization.⁹ This is accompanied by an intense proliferation and radial migration of cerebellar granule cells, from the external germinal layer (EGL) towards the internal granule layer (IGL). Although Purkinje cells (PCs) are generated between embryonic days 13 and 15, significant maturation of PCs (e.g., dendritic tree development) still occurs postnatally.⁹ The postnatal maturation of the cerebellum renders it particularly vulnerable to harmful effects of perinatal virus infections.^{9,15,18}

Many viruses are capable of infecting the cerebellum in both natural and experimental infection.^{19–22} In many of these cases, little to no cerebellar pathology results. However, in cases of lymphocytic choriomeningitis virus (LCMV), parvovirus and neonatal Borna disease virus (BDV) infection, cerebellar pathology is clearly evident.^{23–25}

The features and pathogenesis of the cerebellar damage caused by these viruses differs substantially. In mice or rats inoculated with LCMV,^{23,26} the cerebellar astrocytes and Bergman glia are the first cells to become infected followed by secondary infection of the PCs and cells of the EGL and IGL. Within two weeks post

Received 29 April 2002; Revised 8 August 2002; Accepted 21 August 2002

Correspondence:

Mikhail V Pletnikov, MD/PhD, Department of Psychiatry and Behavioral Sciences, Johns Hopkins University School of Medicine, 720 Rutland Avenue, Ross 618, Baltimore, MD 21205 USA.
Tel: +1 410 955 2996. Fax: +1 410 614 0013.
E-mail: mpletnik@jhmi.edu

© 2003 Taylor & Francis

inoculation (p.i.), a rapidly progressive CD8⁺ T-cell mediated destruction of the cerebellum ensues. In natural and experimental infection of numerous species with parvovirus,^{15,24} there is a selective destruction of the EGL prior to postnatal migration, leading to abnormal foliation and a nearly total disappearance of the IGL. No other cell types become infected. Unlike the cerebellar damage induced by LCMV, that induced by parvovirus is due to direct virus mediated cell lysis.¹⁵

In contrast to LCMV and parvovirus infections, neither immune-mediated nor direct viral lysis appear to contribute to BDV-induced cerebellar injury.²⁵ In this review, we critically evaluate the existing data about possible mechanisms of cerebellar damage in BDV-infected rats and indicate future directions in studying the pathogenesis of BDV-induced cerebellar abnormalities.

Borna disease virus

BDV, the prototype of the family *Bornaviridae*, is an enveloped spherical virus carrying an 8.9 kb single-stranded, non-segmented RNA with negative polarity that replicates in the nucleus.²⁶ BDV is a natural pathogen in a wide range of mammalian and avian species, from rhesus monkeys to ostriches.²⁷ Although it is possible that in some hosts BDV infection may not be associated with inflammatory responses, in most naturally infected animals, BDV causes a sporadically occurring progressive immune-mediated viral encephalomyelitis with striking behavioral disturbances also known as Borna disease (BD). Despite a very robust host immune response, BDV causes persistent infection of neurons and astrocytes, i.e. no viral clearance.²⁷ *In vitro*, BDV also replicates persistently and noncytolytically.²⁸ While there have been reports on prevalence of anti-BDV antibodies in psychiatric patients and on the isolation of viral RNA from postmortem brain tissue, a putative role of BDV infection in the causation of human neuropsychiatric disorders remains controversial.²⁹

Neonatal BDV infection

In contrast to classical BD, experimental intracerebral injections of BDV to newborn, immunologically immature Lewis rats leads to selective neurodevelopmental abnormalities with distinct behavior deficits in the absence of the destructive global inflammatory responses (encephalitis and meningitis) seen in rats inoculated as adults.^{30,31}

Narayan et al. and Hirano et al. were the first to describe the non-inflammatory BDV brain infection in neonatal Lewis rats.^{30,31} Later, Carbone et al. characterized several hallmark brain abnormalities of neonatal BDV infection.³² Recently, neonatal BDV infection has been recognized as a model of human neurodevelopmental disorders^{25,33} in which a perinatal injury to the

developing CNS appears to play a leading pathogenic role.^{34,35}

Intracranial injection of the infectious virus in a newborn rat pup within first 24–48 hours after birth is the most common way of inducing neonatal BDV infection in rats. Neonatally BDV-infected rats exhibit no overt signs of the CNS infection, such as malaise, paresis, aggressiveness, and anorexia.^{30–32} Infected rats have normal body shape and proportion but are overall smaller than uninfected control pups.^{32,36} Differences in the overall body size and weight begin to emerge as early as at day 12 p.i.³⁷ The basis for runting is unclear. Notably, levels of glucose, growth hormone, and insulin-like growth factor-1 have been found to be unaltered,³⁶ and the amount of food consumed by neonatally BDV-infected and uninfected rats over the 24-hour period were similar.³⁸

BDV-induced neuropathology

Several days after infection, viral antigens and RNA can be found in neurons of discrete brain regions, most notably in the olfactory bulb, the hippocampus (CA3 and CA4 areas), the frontal cortex and the cerebellum (cortex and nuclei).^{32,38,39} By the end of the third postnatal week, viral antigens are detected in neurons of most brain regions. Following infection of neurons, viral antigen is also found in glial cells. Astrocytes, oligodendrocytes, ependymal cells, and Schwann cells in the peripheral nervous system all express BDV markers.^{32,40} The temporal dissociation between neuron and glial cell infection suggests that glial cells may become infected due to a release of progeny virus by infected neurons. For example, Bergmann glial cells in the cerebellum become infected only after prior infection of PCs.³⁸ Furthermore, the hypothesis that glial cells are secondarily targeted by BDV may also explain a greater number of infected neurons compared to that of infected glial cells.^{33,41} Notably, no infection has been detected in brain microglial cells, epithelial cells of choroids plexus or endothelial cells, consistent with the demonstration that macrophage cell lines are apparently resistant to BDV infection.⁴¹ In the late stages of neonatal infection, BDV spreads centrifugally by anterograde axonal transport and infects most inner organs innervated by peripheral or autonomic nerves.²⁷ This invasion of BDV in extraneural tissues of neonatally BDV-infected rats has been attributed to the absence of neutralizing antibodies that may limit spreading BDV infection outside the CNS.⁴²

Although BDV exhibits a noncytolytic strategy of replication *in vitro*,²⁸ neonatal BDV infection selectively damages brain regions undergoing substantial postnatal development, including the cerebellum, the dentate gyrus (DG) of the hippocampus and the neocortex.²⁵

Cerebellum

Cerebellar injury is one of the most salient morphological features of neonatal infection (Figure 1). Interestingly, despite an overall decrease in the size, BDV-infected cerebellum appears to retain normal foliation and laminar organization.^{41,43} In the cerebellum, Purkinje cells (PCs) are the predominant, if not only, cells harboring the viral markers. Viral protein expression can be seen in PCs as early as day 3 p.i.^{38,41,43} In contrast to LCMV and parvovirus infections, neonatal BDV infection induces a prominent loss of PCs, with up to 75% of PCs dropping out by seven months p.i.⁴³ Although the exact timing of PCs loss is still unclear, one study has estimated the onset to be between days 27 and 33 p.i.⁴⁴ A loss of PCs and their dendrites in the molecular layer (ML) has been suggested to play a major role in markedly reducing cerebellum size.^{41,43}

Unlike LCMV and parvovirus, BDV does not appear to infect cerebellar granule cells. Nevertheless, BDV-associated loss of granule cells has been suggested.^{38,41,44} Interestingly, granule cells death may depend on the time of infection. For example, BDV infection at postnatal day

15 did not cause damage to the IGL.⁴⁵ Since PCs still probably die under those conditions, less damage to the granule cells in rats infected with BDV at postnatal day 15 appears to be in line with findings that survival of granule cells depends on PCs integrity primarily during an early critical period.^{46,47} Indeed, studies on mutant *pcd* mice, mutant shaker Sprague-Dawley rats and spastic Han-Wistar rats have demonstrated that late dropout of PCs has little impact on granule cell numbers.^{14,48-50}

Other brain regions affected by BDV

In addition to damage to the cerebellum, neonatal BDV infection affects the postnatal maturation of the hippocampus. In the hippocampus, the virus primarily targets neurons of the CA3 and CA4 areas.²⁷ Curiously, despite this high replication of BDV, there is little overt damage to the neurons in the CA subfields. In contrast, BDV infection of dentate gyrus (DG) neurons is associated with their continuing loss and eventual complete disappearance by day 45–55 p.i.^{32,33,44} Since the vast majority of granule neurons of DG are generated after birth, the proliferating activity of these cells may explain their selective vulnerability to the virus.⁵¹

Neonatal BDV infection also induces cortical shrinkage.^{41,52} A recent report has shown that up to 30% of cortical neurons are lost in BDV-infected rats by 45 days p.i.⁵² A selective decrease in neurons with a diameter over 100 μm and with positive immunostaining for parvalbumin suggest that both pyramidal and GABA-ergic neurons may be particularly vulnerable to neonatal BDV infection.

As neurogenesis in the olfactory bulb continues well into adulthood in rats,⁵³ and as BDV infects neurons of the olfactory bulb,^{33,41} it is conceivable that an appreciable cell loss might be found upon a closer examination. Thus far, however, there have been no documented observations of BDV-induced damage to the olfactory bulb.

Putative mechanisms of BDV-induced cerebellar injury

The precise mechanisms of virus-induced neuronal loss in the cerebellum remain unclear. Both direct and indirect effects of virus infections could lead to neuronal death. Figure 2 presents a hypothetical view of pathogenic events mediating neuronal loss in BDV-infected cerebellum.

There have been several reports on possible mechanisms by which BDV could directly affect normal neuronal function and trigger cell death. For example, BDV may directly alter responses of neurons to trophic factors crucial for their survival.⁵⁴ BDV has been found to block neurite outgrowth in neuron-like PC12 cells in response to nerve growth factor (NGF). The lack of response to NGF has been associated with down-regulation of NGF

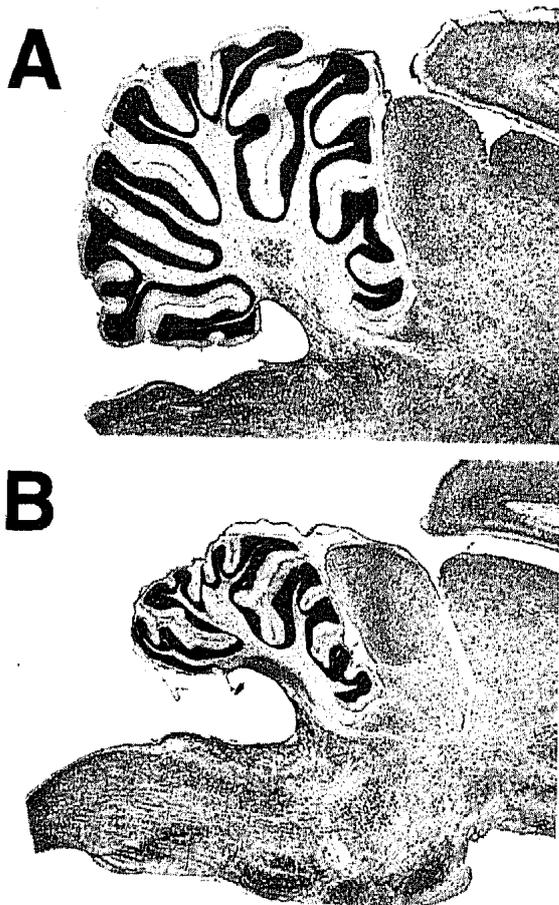

Figure 1
Neonatal BDV infection-induced damage to the cerebellum. Representative sagittal brain sections from sham-inoculated (A) and neonatally BDV-infected (B) rats at postnatal day 30, stained with cresyl violet. Note reduced cerebellar size in the BDV-infected rat (B). Original magnification $\times 12.5$.

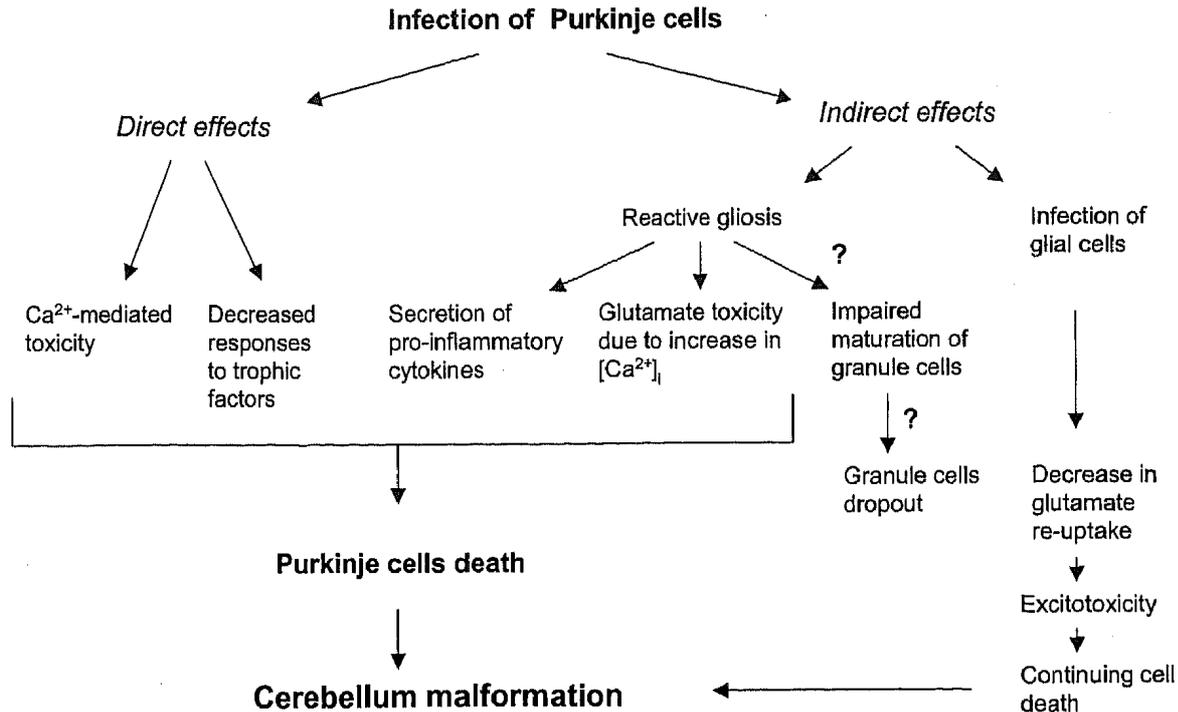

Figure 2

A proposed model outlines pathogenic processes involved in BDV-associated cerebellar injury. The observed cerebellar developmental abnormality is largely believed to be the result of both direct and indirect effects of BDV-infection of the Purkinje cells. In the case of direct effects, both calcium mediated toxicity and altered responses to trophic factors may occur and can lead to Purkinje cell death. Purkinje cell death can also be the consequence of indirect effects of BDV-infection. For example, BDV-infected Purkinje cell-mediated gliosis and glial infection can lead to secretion of pro-inflammatory cytokines, glutamate toxicity and excitotoxicity, all of which may be responsible for Purkinje cell loss. In addition, there is some evidence that granule cell loss resulting from impaired maturation (e.g., suppressed proliferation and/or migration) may also contribute to the cerebellar malformation.

receptors and inhibition of translocation of activated extracellular signal-regulated kinase (ERK) to the nucleus in cells.⁵⁴ Similarly, virus-associated reduction in expression of mRNAs coding for neurotrophin receptors, TrkB and TrkC, has been noted in BDV-infected cerebellum three weeks p.i. and later.⁴⁴ Interestingly, BDV-induced down-regulation of neurotrophin receptors precedes the onset of a PCs loss, suggesting a putative role of neurotrophin disturbances in BDV-induced cerebellar damage.⁴⁴ Additionally, BDV may directly interfere with normal brain maturation by binding of the virus phosphoprotein (P) to amphoterin, a 30-kDa neurite outgrowth factor abundantly present in the developing brain⁵⁵ and important in cell process outgrowth and migration activity.⁵⁵

Other plausible targets of direct virus effects could include synaps and the axonal transport machinery because BDV appears to spread along nerve fibers and synaptic contacts.⁵⁶ In this way, BDV might directly affect supply and trafficking of physiologically active compounds, e.g., growth factors. For example, a progressive decline in expression of growth-associated protein 43 (GAP-43, a presynaptic membrane phosphoprotein that accumulates in neuronal growth cones) and synaptophysin (SYN, a 38 kDa calcium-binding protein present in the membranes of presynaptic vesicles) has been noted in the brains of BDV-infected rats.⁵² Thus,

these data suggest that BDV may directly impair crucial neuronal functions, and, in doing so, might either directly initiate cell death or render infected neurons highly susceptible to adverse effects of factors secreted by neighboring astrocytes and microglia cells.

Proliferation and activation of astrocytes and microglia, a common hallmark of neuronal damage, are seen in neonatally BDV-infected rats.⁵⁷ A significant increase in immunoreactivity of an astrocyte-specific marker, the glial fibrillary acidic protein, is seen as early as at day three p.i.³⁸ followed by continued astrocytosis in the areas of greatest neuronal damage, i.e., the cerebellum, DG of the hippocampus and the neocortex.^{32,39} Intense microglial activation is also noted in BDV-infected brain.^{41,58} Activated astrocytes and microglia are known to secrete soluble factors that may exert adverse effects on neurons.⁵⁷ BDV-associated activation of these cells, important participants in the CNS's resident immune system, leads to secretion of pro-inflammatory molecules, and exemplifies putative indirect mechanisms of virus-related brain injury.

Several groups have demonstrated alterations in the levels of cytokine gene expression in brains of neonatally BDV-infected rats.^{33,58,59} Localization of increased expression of pro-inflammatory cytokine mRNAs to sites of major neuronal loss supported the hypothesis that pro-inflammatory soluble factors may be responsible for

BDV-associated neuronal damage. A sustained up-regulation in expression of RNAs for chemokines IP-10 and RANTES and chemokine receptors, CCR5 and CX₃CR1 has been also demonstrated in brains of BDV-infected rats as early as at day 14 p.i.^{60,61} Elevated mRNA levels for IP-10 have been shown to be particularly conspicuous in cerebellar astrocytes and the Bergmann glial cells, suggesting that they may serve as an astrocytic alarm signal by which immune cells are recruited for the elimination of infected neurons (e.g., PCs).^{60,61} Alternatively, recent reports have indicated that in addition to their participation in immune responses, chemokines could be also involved in the mechanisms of normal brain maturation.⁶² Thus, by altering normal function of cytokines/chemokines pathways in the developing brain, BDV could produce neuronal damage.

A pathogenic role of astrocytosis and microgliosis in BDV-associated injury can be further highlighted by comparing two strikingly different outcomes of BDV infection in rats and mice. Unlike the profound neurodevelopmental damage in BDV-infected rats, BDV infection in some strains of mice is not associated with appreciable brain abnormalities.^{63,64} Although the reasons for such discrepancies remain obscure, it is important to note that the absence of histopathological changes in C57BL/10J- β 2m mice with a targeted disruption of the β 2-microglobulin gene and the lack of CD8+T cells is associated with minimal, if any, up-regulation of pro-inflammatory cytokines (e.g., TNF- α and IL-1 β).^{63,64} These data suggest that an attenuated or absent cytokines response might explain the lack of frank brain alterations in some strains of BDV-infected mice.

Little is known about the exact mechanisms of PCs death. Although PCs have been proposed to undergo apoptotic elimination, these data are not universally accepted.^{33,44} Also, there is no information on what particular features of PCs may be responsible for their enhanced sensitivity to effects of neonatal BDV infection. PCs are GABA-ergic neurons,^{12,46} and GABA-ergic neurons of the neocortex and hippocampus have been shown to be particularly vulnerable to external insults, including virus infections.⁶⁵ Thus, it has been suggested that specific characteristics of GABA-ergic neurons as high concentrations of calcium-binding proteins predispose PCs to calcium-mediated toxicity.⁴¹ BDV-associated calcium-mediated toxicity might be related to BDV-induced alterations in $[Ca^{2+}]_i$ in astrocytes. If BDV-stimulated increase in $[Ca^{2+}]_i$ propagates as Ca^{2+} waves through gap-junctionally coupled astrocytes,⁶⁶ it could lead to glutamate release and resultant excitotoxicity.⁶⁷

While glia cells appear to become infected after neuron infection occurs (e.g., 30 days p.i.),^{33,38,58} BDV infection of astrocytes might also play a role in a continuing neuronal loss, especially at later time points when expression of cytokines and chemokines appears to subside.^{33,38} For example, BDV-associated decrease in

astrocytic re-uptake of glutamate might contribute to processes of excitotoxicity.⁶⁸

The mechanisms of granule cell loss in BDV-infected rats remain undetermined. A loss of trophic support from infected/dying PCs is one possible pathogenic factor,⁴⁶ aborting the development of normal numbers of granule cells within weeks of infection. In addition, there is a suggestion of continuing death of granule cells beyond initial cerebellar development, as one study reported a 2–6-fold increase in numbers of apoptotic granule cells between days 14 and 48 p.i. in BDV-infected rats compared to control animals.⁴⁴ Similar to PCs death, apoptotic elimination of granule cells might be a result of glutamate-mediated toxicity.^{65,67}

Neurochemical alterations and cerebellar dysfunction

The cerebellum receives monoaminergic innervation from neurons within the reticular formation.^{69,70} Serotonin (5-HT) and norepinephrine (NE) modulate the firing rate of PCs *in vivo* and *in vitro*.^{69,70} Neonatal BDV infection has been shown to significantly increase concentrations of 5-HT and NE in the damaged cerebellum.⁷¹ Increased tissue content for 5-HT and NE has been proposed to result from monoamine hyperinnervation of the hypoplastic cerebellum.⁷¹ A similar phenomenon has been described for neurochemical alterations induced by methylazoxymethanol acetate (MAM), a compound that kills proliferating neurons and leads to hypoplasia of a brain region, e.g., cortex.⁷² Since MAM-induced hypoplasia of the cortex does not affect ingrowing monoamine afferents, relative hyperinnervation of the region with increased monoamine levels ensues, i.e., the same amount of monoamine fibers in a smaller region.⁷² By the same token, smaller cerebella in BDV-infected rats may receive abnormally increased monoamine innervations as well. Functional outcomes of monoamine hyperinnervation remain unclear. Hyperinnervation might lead to over-stimulation of postsynaptic 5-HT and NE receptors and might affect the regulatory actions of the cerebellar cortex on neurons in the brainstem and spinal motor centers.^{69,70}

Although hormones have been shown to exert powerful influence on postnatal development of the brain,⁷³ effects of neonatal BDV infection on different hormonal systems have not been investigated. One study reported no virus-associated changes in levels of growth hormone and insulin-like growth factor-1.³⁶ Weissenbock et al.⁴¹ found no histological alterations in adrenals of neonatally BDV-infected rats, suggesting no overt adrenal damage.

BDV-associated behavioral deficits

In the rat, cerebellum-controlled behaviors have a discrete, organized pattern of evolution, paralleling the physical development of the cerebellum. For example,

the ability to maintain static quadruped posture precedes the ability to maintain quadruped posture during movement, which is followed by the acquisition of simple motor skills.⁷⁴ Thus, studying the development of motor and balance skills in neonatally BDV-infected rats across the postnatal period allows for an analysis of possible causative relationships between unfolding pathological events and the expression of particular behavioral alterations. Recently, a developmental time course of sensorimotor deficits in developing BDV-infected rats (postnatal days 4–30) has been described.³⁷

Significant effects of neonatal BDV infection on the motor development were first observed at the end of the second postnatal week, a time when infected rat cerebella begin to show typical BDV-induced developmental injury.^{33,38} Importantly, BDV-associated sensorimotor impairments were not observed across all tests in developing rats. For instance, there were no differences between the two groups in the vibrissae placing and twine climbing tests, suggesting that certain mechanisms of exteroceptive sensation remained unaffected by the virus infection.¹⁴ The deficient performance of neonatally BDV-infected rats in placing, grasping, bar holding tests and in their ability to hang on a dowel may indicate developmental alterations in the proprioceptive system.⁷⁵ Furthermore, observed deficits in righting and negative geotropism appear to be associated with abnormal maturation of the ability to integrate tactile and vestibular stimuli and/or damage to the central vestibular system.⁷⁶ Testing the acoustic startle responses in BDV-infected rats revealed signs of affected auditory-somatosensory integration as evidenced by decreased within-session habituation of the acoustic startle response.¹⁴ Most dramatic BDV-associated deficits have been noted in the tests that required the extensive use of hind limbs and balance, i.e., the bar holding and bar crossing tests. Notably, hind limb weakness and the lack of hind limb coordination have been consistently found in animals with cerebellar growth retardation and/or cerebellar injury.^{77,78}

When compared to other natural and experimental teratogens affecting the cerebellum development, neonatal BDV infection produced both similar and specific behavioral abnormalities.^{10,18} Similar to effects of neonatal BDV infection, neonatal cerebellumectomy results in deficient righting and geotaxis responses. In contrast, placing reactions were significantly affected in BDV-infected rats but remained intact following hemicerebellumectomy.^{11,73} With respect to impairments in placing and grasping, neonatally BDV-infected rats were similar to shaker mutant rats with degeneration of PCs.¹⁴ It is tempting to speculate that a continuing loss of PCs in the both conditions might contribute to comparable disease outcomes. Alternatively, since PCs become infected with the virus as early as at day 3 p.i.,³⁸ impairments in some sensorimotor behaviors could be due to functional deficits in PCs long before those neurons die.⁷⁹

Our data have indicated that neonatal BDV infection may be associated with a delayed expression of some

sensorimotor abnormalities. The acoustic startle response is a case in point. While the magnitudes of the acoustic startle response have been found to be similar between uninfected and infected rats at day 17 and 23 p.i., later on, BDV-infected animals demonstrated significantly lower startle responsiveness compared to control rats. This late appearance of an abnormality may represent a phenomenon known as “growing into a deficit” wherein some motor behaviors develop normally despite damage but become defective during subsequent development.⁸⁰ Delayed alterations in the startle responses might be explained by continuing dropout of PCs.^{41,43}

In addition to the motor and balance abnormalities, BDV-infected rats demonstrate various deficits in circadian rhythm and sleep cycle,³⁶ emotional responses,^{81,82} learning and memory abilities,^{82,83} and social behaviors.⁸⁴ It is tempting to speculate that locomotor hyper-reactivity to novelty and abnormal social (play) behavior in one-month-old infected rats might be largely associated with BDV-induced damage to the cerebellum.^{38,84} However, even if histological signs of BDV-associated injury are not clearly present in one-month-old rats, one cannot completely rule out a contribution of functional abnormalities in hippocampal and cortical circuitries due to BDV infection, leading to some emotional and cognitive deficits.

Perspectives

Our understanding of the mechanisms underlying BDV-induced developmental damage to the cerebellum remains preliminary. There are several important issues that need to be addressed. The exact timing of PCs dropout as well as characterization of the types of neurons that are affected needs more rigorous quantitative analyses.

An observation that BDV-induced neuronal loss in the cerebellum is characterized by a regional pattern³⁸ is also worth exploring. One could hypothesize that the phenomenon of regional vulnerability may be associated with a differential connectivity of different cerebellar regions with the frontal brain regions where BDV infection first occurs that provides the virus with a variable access to cerebellar areas.

The molecular mechanisms of virus-induced neuronal death also remain unclear. Identification of glial cell-secreted toxic factors and the temporal analysis of their expression in relation to neuronal death appear to be a fruitful area for future research. In this context, reductionistic approaches in organotypic and/or cell culture systems, allowing for direct examinations of effects of chemokines and cytokines, will be especially fruitful.

Although PCs have been proposed to die via apoptosis, the available data are not conclusive. Notably, while apoptosis in BDV-infected brain significantly declines by the end of the first month,³³ PCs continue to die

thereafter,⁴³ suggesting that other processes may be involved. The mechanisms underlying the selective vulnerability in PCs require further study as well, including exploration of the role of calcium-binding proteins in BDV-induced PC dropout. One of the promising approaches to address the complexity of virus–neuron interaction could include powerful tools of genomics and proteomics, helping identify genes and their protein products that mediate neurons' responses to virus invasion and neuronal adaptation to virus replication.

Given the important role of hormones in neurodevelopment,⁷³ future investigations are clearly required to explore effects of potential BDV-induced endocrine disturbances on survival of neurons in the cerebellum.

A putative role of alterations in nutritional conditions needs further clarifications as well. Albeit a cumulative 24-hour food intake remained unchanged in neonatally BDV-infected rats when tested as adults,³⁸ BDV infection is associated with the inhibition of the body weight gain in developing rats. There may be several reasons for inhibition of weight gain in infected rats. One could include increased energy expenditure as suggested by an elevated food intake in BDV-infected rats when their food intake was calculated in relation to their body weight.³⁸ Also, decreased nutrients absorption in infected gastrointestinal tract may be a factor. In addition, abnormal suckling behavior in BDV-infected rats may lead to attenuated weight gain as well. Thus, there is a possibility that neonatal BDV infection produces postnatal malnourishment that per se can lead to cerebellar

damage and behavioral deficits,⁸⁵ indicating a need in direct comparisons of effects of postnatal malnourishment and BDV infection.

From a broader perspective, neonatal BDV infection can serve as a valuable model for addressing more general issues in the pathogenesis of neurodevelopmental damage. Specifically, a role of host factors in differential vulnerability to environmental insult could be evaluated by comparing extent and features of BDV-associated cerebellar abnormalities in different genetically characterized strains. For example, recent experiments in mice and gerbils have demonstrated great variability in the neurobehavioral disease in neonatally BDV-infected animals of other species, suggesting the species-specific pathogenic mechanisms.^{86–88} BDV-induced cerebellar damage has been mostly studied in Lewis rats. However, cerebellar pathology could be evaluated in other rat strains that are characterized by greater or less sensitivity to environmental teratogens. This approach may uncover particular traits that are responsible for different pathological and neurological outcomes of the same virus infection.⁸⁹

In conclusion, neonatal BDV infection of the brain provides an important model for the investigation of multidisciplinary mechanisms of neurodevelopmental damage and its functional outcomes.

Acknowledgement

The study was supported by the NIH grant RO1 MH48948-08A1.

References

1. Watson PJ. Nonmotor function of the cerebellum. *Psychol Bull* 1978; 85: 944–967.
2. Schmahmann JD. An emerging concept. The cerebellar contribution to higher function. *Arch Neurol* 1991; 48: 1178–1187.
3. Snider SR. Cerebellar pathology in schizophrenia—cause or consequence? *Neurosci Biobehav Rev* 1982; 6: 47–53.
4. Martin P, Albers M. Cerebellum and schizophrenia: a selective review. *Schizophr Bull* 1995; 21: 241–250.
5. Bauman ML, Filipek PA, Kemper TL. Early infantile autism. *Int Rev Neurobiol* 1997; 41: 367–88.
6. Pierce K, Courchesne E. Evidence for a cerebellar role in reduced exploration and stereotyped behavior in autism. *Biol Psychiatry* 2001; 49: 655–664.
7. Giedd JN, Blumenthal J, Molloy E, Castellanos FX. Brain imaging of attention deficit/hyperactivity disorder. *Ann N Y Acad Sci* 2001; 931: 33–49.
8. Rapoport M, van Reekum R, Mayberg H. The role of the cerebellum in cognition and behavior: a selective review. *J Neuropsychiatry Clin Neurosci* 2000; 12: 193–198.
9. Altman J, Bayer SA. *Development of the Cerebellar System in Relation to its Evolution, Structure, and Functions*. Boca Raton: CRC Press, 1997.
10. Caston J, Lalonde R, Delhaye-Bouchaud N, Mariani J. The cerebellum and postural sensorimotor learning in mice and rats. *Behav Brain Res* 1998; 95: 17–22.
11. Molinari M, Petrosini L, Gremoli T. Hemispherectomy and motor behaviour in rats. II. Effects of cerebellar lesion performed at different developmental stages. *Exp Brain Res* 1990; 82: 483–492.
12. Funnun F, Lock EA. Cerebellum as a target for toxic substances. *Toxicol Lett* 2000; 112–113: 9–16.
13. Brunson KL, Khanna A, Cromwell HC, Cohen RW. Effects of the noncompetitive NMDA antagonists MK-801 and ketamine on the *Spastic Han-Wistar Mutant*: A rat model of excitotoxicity. *Dev Neurosci* 2001; 23: 31–40.
14. Wolf LW, LaRegina MC, Tolbert DL. A behavioral study of the development of hereditary cerebellar ataxia in the shaker rat mutant. *Behav Brain Res* 1996; 75: 67–81.
15. Johnson RT. *Viral Infections of the Nervous System*. Philadelphia: Lippincott-Raven, 1998.
16. Yolken RH, Torrey EF. Viruses, schizophrenia and bipolar disorders. *Clin Microbiol Rev* 1995; 8: 131–145.
17. Pearce BD. Schizophrenia and viral infection during neurodevelopment: a focus on mechanisms. *Mol Psychiatry* 2001; 6: 634–646.
18. Ferguson SA. Neuroanatomical and functional alterations resulting from early postnatal cerebellar insults in rodents. *Pharmacol Biochem Behav* 1996; 55: 663–671.
19. Rubin SA, Pletnikov M, Taffs R, Wright KE, Brown EG, Carbone KM. Evaluation of a neonatal rat model for prediction of mumps virus neurovirulence in humans. *J Virol* 2000; 74: 5382–5384.
20. Takano T, Uno M, Yamano T, Shimada M. Pathogenesis of cerebellar deformity in experimental Chiari type I malformation caused by mumps virus. *Acta Neuropathol*. 1994; 87: 168–173.

21. Bonthius DJ, Mahoney J, Buchmeier MJ, Karacay B, Taggard D. Critical role for glial cells in the propagation and spread of lymphocytic choriomeningitis virus in the developing rat brain. *J Virol* 2002; 76: 6618–6635.
22. Raine CS, Fields BN. Reovirus type III encephalitis—a virologic and ultrastructural study. *J Neuropathol Exp Neurol* 1973; 32: 19–33.
23. Pletnikov MV, Moran TH, Carbone KM. Borna disease virus infection of the neonatal rat: developmental brain injury model of autism spectrum disorders. *Frontiers Bioscience* 2002; 7: 593–607.
24. Oster-Granite ML, Herndon RM. The pathogenesis of parvovirus-induced cerebellar hypoplasia in the Syrian hamster, *Mesocricetus auratus*. Fluorescent antibody, foliation, cytoarchitectonic, golgi and electron microscopic studies. *J Comp Neurol* 1985; 169: 481–522.
25. Monjan AA, Gilden DH, Cole GA, Nathanson N. Cerebellar hypoplasia in neonatal rats caused by lymphocytic choriomeningitis virus. *Science* 1971; 171: 194–196.
26. de la Torre JC. Molecular biology of borna disease virus: prototype of a new group of animal viruses. *J Virol* 1994; 68: 7669–7675.
27. Gosztonyi G, Ludwig H. Borna disease—neuropathology and pathogenesis. *Curr Top Microbiol Immunol* 1995; 190: 39–73.
28. Herzog S, Rott R. Replication of Borna disease virus in cell culture. *Med Microbiol Immunol* 1980; 168: 153–158.
29. Carbone K. Borna disease virus and human disease. *Clinical Microbiol Rev* 2001; 14: 513–527.
30. Narayan O, Herzog S, Frese K, Scheefers H, Rott R. Behavioral disease in rats caused by immunopathological responses to persistent borna virus in the brain. *Science* 1983; 220: 1401–1403.
31. Hirano N, Kao M, Ludwig H. Persistent, tolerant or subacute infection in Borna disease virus-infected rats. *J Gen Virol* 1983; 64: 1521–1530.
32. Carbone KM, Park SW, Rubin SA, Waltrip II RW, Vogelsang GB. Borna disease: association with a maturation defect in the cellular immune response. *J Virol* 1991; 65: 6154–6164.
33. Hornig M, Weissenbock H, Horscroft N, Lipkin WI. An infected-based model of neurodevelopmental damage. *Proc Natl Acad Sci USA* 1999; 96: 12102–12107.
34. Ciaranello AL, Ciaranello RD. The neurobiology of infantile autism. *Annu Rev Neurosci* 1995; 18: 101–28.
35. Lord KE, Cook B, Leventhal N, Amaral DG. Autism spectrum disorders. *Neuron* 2000; 28: 355–363.
36. Bautista JR, Rubin SA, Moran TH, Schwartz GJ, Carbone KM. Early and persistent abnormalities in rats with neonatally acquired Borna disease virus infection. *Brain Res Bull* 1994; 34: 31–40.
37. Pletnikov M, Rubin S, Carbone K, Moran T, Schwartz GJ. Neonatal Borna disease virus infection (BDV)-induced damage to the cerebellum is associated with sensorimotor deficits in developing Lewis. *Dev Brain Res* 2001; 126: 1–12.
38. Bautista JR, Rubin SA, Moran TH, Schwartz GJ, Carbone KM. Developmental injury to the cerebellum following perinatal Borna disease virus infection. *Dev Brain Res* 1995; 90: 45–53.
39. Gonzalez-Dunia D, Sauder Ch, De la Torre JC. Borna disease virus and the brain. *Brain Res Bull* 1997; 44: 647–664.
40. Carbone KM, Trapp BD, Griffin JW, Duchala CS, Narayan O. Astrocytes and Schwann cells are virus-host cells in the nervous systems of rats with borna disease. *J Neuropathol Exp Neurol* 1989; 48: 631–644.
41. Weissenbock H, Hornig M, Hickey WF, Lipkin WI. Microglial activation and neuronal apoptosis in Bornavirus infected neonatal Lewis rats. *Brain Pathol* 2000; 10: 260–272.
42. Stitz L, Noske K, Planz O, Furrer E, Lipkin WI, Bilzer T. A functional role for neutralizing antibodies in Borna disease: influence on virus tropism outside the central nervous system. *J Virol* 1998; 72: 8884–8892.
43. Eisenman LM, Brothers R, Tran MH, Kean RB, Dickson GM, Dietzschold B, Hooper DC. Neonatal Borna disease virus infection in the rat causes a loss of Purkinje cells in the cerebellum. *J Neurovirol* 1999; 5: 181–189.
44. Zocher M, Czub S, Schulte-Monting J, de la Torre JC, Sauder C. Alterations in neurotrophin and neurotrophin receptor gene expression patterns in the rat central nervous system following Borna disease virus infection. *J NeuroVirol* 2000; 6: 462–477.
45. Rubin S, Bautista J, Moran T, Schwartz G, Carbone KM. Viral teratogenesis: brain developmental damage associated with maturation state at time of infection. *Dev Brain Res* 1999; 112: 237–244.
46. Goldowitz D, Hamre K. The cells and molecules that make a cerebellum. *Trends in Neurosci.* 1998; 21: 375–382.
47. Smeyne RJ, Chu T, Lewin A, Bian F, Crisman S, Kunsch C, Lira SA, Oberdick J. Local control of granule cell generation by cerebellar Purkinje cells. *Mol Cell Neurosci* 1995; 6: 230–251.
48. Mullen Rj, Eicher EM, Sidman RL. Purkinje cell degeneration, a new neurological mutation in the mouse. *Proc Natl Acad Sci USA* 1976; 73: 208–212.
49. Tolbert DL, Ewald M, Gutting J, LaRegina MC. Spatial and temporal pattern of Purkinje cell degeneration in *shaker* mutant rats with hereditary cerebellar ataxia. *J Comp Neurol* 1995; 355: 490–507.
50. Wagemann E, Schmidt-Kastner R, Block F, Somtag KH. Neuronal degeneration in hippocampus and cerebellum of mutant spastic Han-Wistar rats. *Neurosci Lett* 1991; 121: 102–106.
51. Gould E, McEwen BS. Neuronal birth and death. *Curr Opin Neurobiol* 1993; 3: 676–682.
52. Gonzalez-Dunia D, Watanabe M, Syan S, Mallory M, Maslah E, de la Torre JC. Synaptic pathology in Borna disease virus persistent infection. *J Virol* 2000; 74: 3441–3448.
53. Turlejski K, Djavadian R. Life-long stability of neurons: a century of research on neurogenesis, neuronal death and neuron quantification in adult CNS. *Prog Brain Res* 2002; 136: 39–65.
54. Hans A, Syan S, Crosio C, Sassone-Corsi P, Brahic M, Gonzalez-Dunia D. Borna disease virus persistent infection activates mitogen-activated protein kinase and blocks neuronal differentiation of PC12 cells. *J Biol Chem* 2001; 276: 7258–7265.
55. Kamitani W, Shoya Y, Kobayashi T, Watanabe M, Lee BJ, Zhang G, Tomonaga K, Ikuta K. Borna disease virus phosphoprotein binds a neurite outgrowth factor, amphoterin/HMG-1. *J Virol* 2001; 18: 8742–8751.
56. Carbone KM, Duchala CS, Griffin JW, Kincaid AL, Narayan O. Pathogenesis of Borna disease in rats: evidence that intra-axonal spread is the major route for virus dissemination and the determinant for disease incubation. *J Virol* 1987; 61: 3431–3440.
57. Becher B, Prat A, Antel JP. Brain-immune connection: immunoregulatory properties of CNS-resident cells. *Glia* 2000; 29: 293–304.
58. Sauder C, de la Torre JC. Cytokine expression in the rat central nervous system following perinatal Borna disease virus infection. *J Neuroimmunol* 1999; 96: 29–45.
59. Plata-Salamán C, Ilyin S, Gayle D, Romanovitch A, Carbone KM. Persistent Borna disease virus infection of neonatal rats causes brain regional changes of mRNAs for cytokines, cytokine receptor components and neuropeptides. *Brain Res Bull* 1999; 49: 441–451.
60. Sauder C, Hallensleben W, Pagemstecher A, Schneckeburger S, Biro L, Pertlick D, Hausmann J, Suter M, Staeheli P. Chemokine gene expression in astrocytes of Borna disease virus-infected rats and mice in the absence of inflammation. *J Virol* 2000; 74: 9267–9280.
61. Rauer M, Pagenstecher A, Schulte-Monting J, Sauder C. Upregulation of chemokine receptor gene expression in brains of Borna disease virus (BDV)-infected rats in the absence and presence of inflammation. *J Neurovirol* 2002; 8: 168–179.
62. Lu M, Grove EA, Miller RJ. Abnormal development of the hippocampal dentate gyrus in mice lacking the CXCR4 chemokine receptor. *Proc Natl Acad Sci USA* 2002; 99: 7090–7095.
63. Hallensleben W, Schwemmle M, Hausmann J, Stitz L, Volk B, Pagenstecher A, Staeheli P. Borna disease virus-induced neurological disorder in mice: infection of neonates results in immunopathology. *J Virol* 1998; 72: 4379–4386.
64. Sauder C, Wolfer DP, Lipp HP, Staeheli P, Hausmann J. Learning deficits in mice with persistent Borna disease virus infection of the CNS associated with elevated chemokine expression. *Behav Brain Res* 2001; 120: 189–201.
65. Benes FM, Berreta S. GABAergic interneurons: implications for understanding schizophrenia and bipolar disorders. *Neuropsychopharmacol* 2001; 25: 1–27.
66. Parri HR, Gould TM, Crunelli V. Spontaneous astrocytic Ca²⁺-oscillations in situ drive NMDAR-mediated neuronal excitation. *Nat Neurosci.* 2001; 4: 803–812.
67. Sattler R, Tymianski M. Molecular mechanisms of glutamate receptor-mediated excitotoxic neuronal cell death. *Mol Neurobiol.* 2001; 24: 107–129.
68. Billaud JN, Ly C, Phillips TR, de la Torre JC. Borna disease virus persistence causes inhibition of glutamate uptake by feline primary cortical astrocytes. *J Virol* 2000; 74: 10438–10446.

69. Dieudonne S. Serotonergic neuromodulation in the cerebellar cortex: cellular, synaptic and molecular basis. *Neuroscientist* 2001; 7: 207–219.
70. Woodward DJ, Moises HC, Waterhouse BD, Yeh HH, Cheun JE. The cerebellar norepinephrine system: inhibition, modulation, and gating. *Prog Brain Res* 1991; 88: 331–341.
71. Pletnikov M, Rubin S, Schwartz G, Carbone K, Moran TH. Effects of neonatal rat Borna disease virus (BDV) infection on the postnatal development of brain monoaminergic systems. *Dev Brain Res* 2000; 119: 179–185.
72. Sanberg PR, Moran TH, Coyle JT. Microencephaly: cortical hypoplasia induced by methylazoxymethanol. In: Coyle, JT, editor, *Animal Models of Dementia*. New York: Alan R. Liss Inc., 1987: 253–278.
73. McEwen BS. Steroid hormone actions on the brain: when is the genome involved? *Horm Behav* 1994; 28: 396–405.
74. Altman J, Sudarshan K. Postnatal development of locomotion in the laboratory rat. *Anim Behav* 1975; 23: 896–920.
75. Petrosini L, Molinari M, Gremoli T. Hemicerebellectomy and motor behaviour in rats. I. Development of motor function after neonatal lesion. *Exp Brain Res* 1990; 82: 472–482.
76. Pellis S, Pellis V. Development of righting when falling from a bipedal standing posture: evidence for the dissociation of dynamic and static righting reflexes in rats. *Physiol Behav* 1994; 56: 659–663.
77. Auvray N, Caston J, Reber A, Stelz T. Role of the cerebellum in the ontogenesis of the equilibrium behavior in the young rat: a behavioral study. *Brain Res* 1989; 505: 291–301.
78. Thullier F, Lalonde R, Cousin X, Lestienne F. Neurobehavioral evaluation of lurcher mutant mice during ontogeny. *Dev Brain Res* 1997; 100: 22–28.
79. Oldstone MB. An old nemesis in new clothing: viruses playing new tricks by causing cytopathology in the absence of cytolysis. *J Infect Dis* 1985; 152: 665–667.
80. Leonard CT, Goldberger ME. Consequences of damage of the sensorimotor cortex in neonatal and adult cats. I. Sparing and recovery of function. *Dev Brain Res* 1987; 32: 1–14.
81. Dittrich W, Bode L, Kao M, Schneider K. Learning deficiencies in Borna disease virus-infected but clinically healthy rats. *Biol Psychiatry* 1989; 26: 818–828.
82. Pletnikov MV, Rubin SA, Schwartz GJ, Moran TH, Sobotka TJ, Carbone KM. Persistent neonatal Borna disease virus (BDV) infection of the brain causes chronic emotional abnormalities in adult rats. *Physiol Behav* 1999; 65: 823–831.
83. Rubin S, Sylves P, Vogel M, Pletnikov M, Moran T, Schwartz G, Carbone KM. Borna disease virus-induced hippocampal dentate gyrus damage is associated with spatial learning and memory deficits. *Brain Res Bull* 1999; 48: 23–30.
84. Pletnikov MV, Rubin SA, Vasudevan K, Moran TH, Carbone KM. Developmental brain injury associated with abnormal play behavior in neonatally Borna Disease Virus (BDV)-infected Lewis rats: a model of autism. *Behav Brain Res* 1999; 100: 30–45.
85. Levitsky DA, Strupp BJ. Malnutrition and the brain: changing concepts, changing concerns. *J Nutr* 1995; 125: 2212S–2220S.
86. Hallensleben W, Schwemmle M, Hausmann J, Stitz L, Volk B, Pagenstecher A, Staeheli P. Borna disease virus-induced neurological disorder in mice: infection of neonates results in immunopathology. *J Virol* 1998; 72: 4379–4386.
87. Watanabe ML, Byeong-Jae W, Kamitani T, Kobayashi H, Taniyama K, Tomonaga K, Ikuta K. Neurological diseases and viral dynamics in the brains of neonatally Borna disease virus-infected gerbils. *Virology* 2001; 282: 65–76.
88. Nishino Y, Kobasa D, Rubin SA, Pletnikov MV, Carbone KM. Enhanced neurovirulence of Borna disease virus variants associated with nucleotide changes in the glycoprotein and L polymerase genes. *J Virol* 2002; 76: 8650–8658.
89. Pletnikov MV, Rubin SA, Vogel MW, Moran TH, Carbone KM. Effects of genetic background on neonatal Borna disease virus infection-induced neurodevelopmental damage. I. Brain pathology and behavioral deficits. *Brain Res* 2002; 944: 97–107.